

Issue #068

In This Issue

- Immunotherapy steps up as Tasmanian devil's advocate
- Zika virus is still a hot topic for the world's medical community
- Is pathology ready for a digital makeover?
- Future digital trends could make pathology the ultimate App for medicine

Welcome to the April 2017 edition of ePathWay

We're still covering topics presented at Pathology Update in February, with one exception. A breakthrough in treating a transmissible cancer that has devastated Tasmanian devils was announced. We're excited because immunotherapy and a Fellow of the Faculty of Science (RCPA) are at the forefront of this great news.

Our other articles (all from Pathology Update) cover:

- · An update on Zika virus.
- Future digital trends in pathology.
- Using digital imaging in pathology.

As always, check in to our <u>Facebook</u> page, review the latest tweets from our CEO Dr Debra Graves (<u>@DebraJGraves</u>) or the College (<u>@PathologyRCPA</u>), to keep up to date with the RCPA and new about pathology.

Interesting Facts

3 to 12 days

The typical incubation period for the Zika

4 to 7 days

symptoms of Zika virus are typically resolved.

Immunotherapy steps up as Tasmanian devil's advocate

32 to 41 days

I he longest reported period between symptom onset and sexual transmission (based on an incubation period of 3-12 days).

Source: Australian Government Department of Health

Important Message



Suggest to a friend

Know someone who might be interested in this website? Why not <u>suggest the website</u> to them.

Previous Editions

Did you miss something from last month? You can view our <u>previous editions</u> at any time.

Subscribe Now!

Subscription is easy! Simply fill in our subscription form.

Links

RCPA Manual

Lab Tests Online

Know Pathology Know Healthcare



An <u>international study</u> involving multiple institutions^[1] over six years has shown that immunotherapy can cure Tasmanian devils of an infectious facial cancer that has ravaged the species for 21 years. This is a significant breakthrough because this unique Aussie animal was listed as Endangered in 2009, mostly due to the deadly effects of devil facial tumour disease (DFTD).

read more »

Zika virus is still a hot topic for the world's medical community

Zika virus disappeared from the world's headlines, especially once the Rio Olympics were done and dusted, but not from the scrutiny of the world's medical community. Professor Dominic Dwyer, medical virologist at the Institute of Clinical Pathology and Medical Research (ICPMR) and at NSW Health Pathology, gave us this update about this mosquito-borne virus.



Is pathology ready for a digital makeover?

Dr Eric Glassy, Anatomical Pathologist and President of the Digital Pathology Association in the USA, invited pathologists at February's Pathology Update to stick out their thumb drives and hitch a ride through the world of digital pathology. He challenged them to envisage the leap from analogue to digital, and along the way zoomed in on six key uses in pathology.



read more » Dr Eric Glassy

Future digital trends could make pathology the ultimate App for medicine

Keeping up with digital trends can be as challenging as keeping up with the Kardashians. Adding the ever-changing medical landscape into the mix amplifies the complexity. Dr Eric Glassy, Anatomical Pathologist and President of the Digital Pathology Association in the USA, monitors digital trends and their application to pathology. He presented three themes at Pathology Update in February.

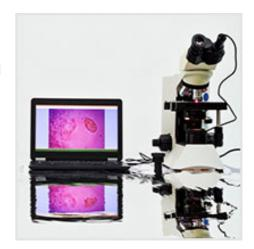

read more »

Copyright © 2017 The Royal College of Pathologists of Australasia

RCPA - Durham Hall - 207 Albion St Surry Hills NSW 2010 AUSTRALIA | (+61) 2 8356 5858 | www.rcpa.edu.au

Privacy Policy | Legal | Disclaimer

Unsubscribe



Published by RCPA

Previous Editions



MARCH 2017 | PUBLISHED BY RCPA

ISSUE #o67

IN THIS ISSUE

- New blood test showing promise for forecasting preeclampsia during pregnancy
- AMH blood test could help women manage their biological clock
- The ups and downs of DOACs
- . PIANO Study is hitting th

Welcome to the March 2017 edition of ePathWay

Pathology Update 2017 has come and gone leaving a surge of shared information in its wake. A record attendance meant many sessions were filled to capacity, such was the interest in the event. Attendees travelled from as far away as Israel, Egypt and Myanmar.

It was also tough choosing just four topics to cover in this edition, but we finally narrowed it down to:

- A blood test to forecast the likelihood of preeclampsia.
- A blood test to measure ovarian cell reserves.
- Increased DOAC usage pointing to a need for greater guidance from

2017

066 - February 2017

067 - March 2017

2016		
<u>055 - February 2016</u>	<u>056 - March 2016</u>	057 - April 2016
<u>058 - May 2016</u>	<u>059 - June 2016</u>	<u>060 - July 2016</u>
<u>061 - August 2016</u>	<u>062 - September 2016</u>	063 - October 2016
<u>064 - November 2016</u>	<u>065 - Dec 2016/Jan 2017</u>	
2015		
044 - February 2015	<u>045 - March 2015</u>	046 - April 2015
<u>047 - May 2015</u>	<u>048 - June 2015</u>	<u>049 - July 2015</u>
<u>050 - August 2015</u>	<u>051 - September 2015</u>	<u>052 - October 2015</u>
053 - November 2015	054 - Dec 2015/Jan 2016	
2014		
033 - February 2014	<u>034 - March 2014</u>	<u>035 - April 2014</u>
<u>036 - May 2014</u>	<u>037 - June 2014</u>	<u>038 - July 2014</u>
039 - August 2014	<u>040 - September 2014</u>	041 - October 2014
<u>042 - November 2014</u>	<u>043 - Dec 2014/Jan 2015</u>	
2013		
022 - February 2013	<u>0</u> 23 - March 2013	024 - April 2013
<u>025 - May 2013</u>	<u>026 - June 2013</u>	<u>027 - July 2013</u>
<u>028 - August 2013</u>	029 - September 2013	030 - October 2013
031 - November 2013	032 - Dec 2013/Jan 2014	
2012		
010 - Dec 2011/Jan 2012	011 - February 2012	012 - March 2012
<u>013 - April 2012</u>	<u>014 - May 2012</u>	015 - June 2012
<u>016 - July 2012</u>	<u>017 - August 2012</u>	018 - September 2012
<u>019 - October 2012</u>	<u>020 - November 2012</u>	021 - December 2012
2011		
001 - March 2011	<u>002 - April 2011</u>	<u>003 - May 2011</u>
004 - June 2011	<u>005 - July 2011</u>	006 - August 2011
007 - September 2011	008 - October 2011	009 - November 2011

« Back to Home Page

Copyright © 2017 The Royal College of Pathologists of Australasia

RCPA - Durham Hall - 207 Albion St Surry Hills NSW 2010 AUSTRALIA | (+61) 2 8356 5858 | www.rcpa.edu.au

Privacy Policy | Legal | Disclaimer



Issue #068

Immunotherapy steps up as Tasmanian devil's advocate



An <u>international study</u> involving multiple institutions^[1] over six years has shown that immunotherapy can cure Tasmanian devils of an infectious facial cancer that has ravaged the species for 21 years. This is a significant breakthrough because this unique Aussie animal was listed as Endangered in 2009, mostly due to the deadly effects of devil facial tumour disease (DFTD).

Prof Greg Woods is a Fellow of the Faculty of Science (RCPA) and Professor of Immunology at the University of Tasmania where he led the DFTD team at the Menzies Institute for Medical Research. He said their research demonstrates that the Tasmanian devil's immune system can target DFTD cancer cells, and that a vaccine is achievable.

"This is almost a eureka moment for us because it's the first time we can say for sure that it was immunotherapy that was making the tumour shrink. It is also an important step along the way to developing a vaccine to protect against DFTD, and potentially for immunotherapy to cure devils of established DFTD," Prof Woods said.

DFTD is a fatal condition characterised by cancers around the head and neck. It is spread through biting, and this impacts its particularly pervasive effect because biting about the face and neck is an integral part of the devils' mating ritual. Once infected, the animal dies within a few months. The only other types of known transmissible cancers are found in soft-shell clams and in some domestic dogs.

"DFTD has been unstoppable because its cancer cells are totally invisible to the Tasmanian devil's immune system. This is because the cancer cells don't express major histocompatibility complex (MHC) proteins that serve as beacons to alert the animal's immune system that there is a foreign invader to attack," Prof Woods explained.

"When we cultured the cancer cells with special cytokines the MHC 'beacon' was turned back on. By immunising devils with these cytokine-treated cells, the animal's immune system was able identify and destroy the cancer cells."

He said this breakthrough confirmed that the devil's immune system is actually its best ally against DFTD.

"It also shows there is a path forward for these animals in terms of a vaccine to protect future generations and potentially treating existing cases. We have now released about 50 vaccinated and microchipped Tasmanian devils into the wild, and we will follow them as best we can to see how they go."

Tasmanian devil fact file

- Its scientific name is Sarcophilus harrisii.
- It is the world's largest extant (living) marsupial carnivore.
- It disappeared from the Australian mainland about 400 years ago, but populations still live in the wild in Tasmania.
- DFTD was first seen in 1996, and devil numbers are estimated to have declined by over 80% as a result of this cancer.

[1] The research was led by the University of Tasmania's Menzies Institute for Medical Research with input from the School of Medicine. It also involved the Walter and Eliza Hall Institute of Medical Research, CSL Ltd, and the Universities of Sydney, Southampton, Southern Denmark and Cambridge.

You are welcome to circulate this article to your contacts, share it on your social media platforms and forward it to any relevant contributors and experts for them to share and post on their websites. If you do reproduce this article in any such fashion you must include the following credit:

This article appeared in the April 2017 Edition of ePathWay which is an online magazine produced by the Royal College of Pathologists of Australasia (http://www.rcpa.edu.au/ Library/Publications/ePathway).

« Back to Home Page

Copyright © 2017 The Royal College of Pathologists of Australasia

RCPA - Durham Hall - 207 Albion St Surry Hills NSW 2010 AUSTRALIA | (+61) 2 8356 5858 | www.rcpa.edu.au

Privacy Policy | Legal | Disclaimer



Issue #068

Zika virus is still a hot topic for the world's medical community

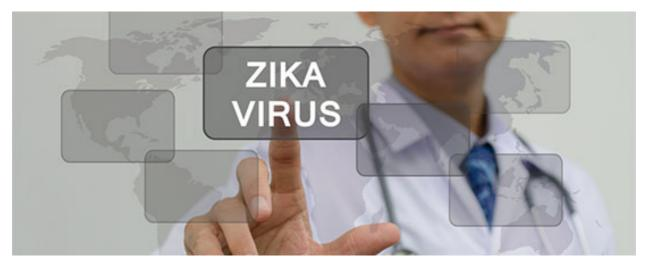

Zika virus disappeared from the world's headlines, especially once the Rio Olympics were done and dusted, but not from the scrutiny of the world's medical community. Professor Dominic Dwyer, medical virologist at the Institute of Clinical Pathology and Medical Research (ICPMR) and at NSW Health Pathology, gave us this update about this mosquito-borne virus.

Zika virus made global headlines after outbreaks in French Polynesia and Brazil. What is the situation now?

The number of cases in the Americas has peaked and fallen, probably because people infected by Zika virus have developed immunity to it and are therefore unlikely to become infected again. Having said that, the effects of the virus will still be there for the life of a baby born with abnormalities associated with their mother being infected by Zika virus. There is still cause for vigilance because there are always babies being born representing a large non-immune population who could potentially become infected in the future.

Is there a proven link between Zika virus and birth abnormalities in babies?

Yes. If a pregnant woman is infected with Zika virus during pregnancy, data has shown that she has a high chance of delivering a baby with a significant birth abnormality, especially if the infection occurs during her first trimester. In fact, the newest data from the past two months shows that over 40% of babies born to mothers infected with Zika virus have some kind of neurological birth abnormality, but not all of them have microcephaly (a condition in which the baby's head is significantly smaller than expected, often due to abnormal brain development.). They are being born with abnormalities that affect their eyes and hearing as well. These neurological birth defects are the reason there is such heightened concern about this virus, as is its ability to be transmitted sometimes through sexual contact and potentially through a blood transfusion.

Can you elaborate on its transmission through sex and blood transfusions?

Sexual transmission causes anxiety in the community, especially in the context of pregnancy or potential pregnancy. It drives

a lot of requests from GPs and obstetricians for testing. There are studies to find out how long the Zika virus stays in the semen and vaginal fluids of infected people, and the time frame in which it can be passed to sexual partners. Current research shows that the Zika virus can remain in semen longer than in other body fluids including vaginal fluids, urine, and blood. As with any transmissible disease, preventive measures such as abstinence or using condoms are advisable if a person suspects they may be exposed to the virus in this way.

Blood transfusion risks are always a concern. However, the <u>Australian Red Cross Blood Service</u> and the <u>New Zealand Blood Service</u> have precautions in place to protect their blood supplies.

What advice would you give to people who may be worried about contracting Zika virus in Australia or New Zealand?

We don't have a local spread of Zika virus in Australia, even though the particular mosquito that transmits the virus – the Aedes species – is present in North Queensland. There are no Aedes mosquitoes in New Zealand. The Zika virus is only a threat when a person returns from a country already infected with the virus, is then bitten by an Aedes mosquito in North Queensland, and that mosquito bites and infects another person. You'd have to say the chance of this happening is quite low, especially when you consider that the person infected with Zika virus is only infectious for a week or so. For these reasons, the risk of transmission by other means in Australia and New Zealand, such as through sexual contact, is also very low. However, if there is a chance of infection, mostly due to sexual contact with a person who has returned from a country where Zika is endemic, then preventive measures should be used.

Zika fact file

- Zika is a Flavivirus, as are Yellow Fever, Dengue, Japanese encephalitis and West Nile viruses.
- It can be transmitted through mosquito bites and from a pregnant woman to her foetus. Less commonly it can be transmitted through sex, and potentially through a blood transfusion.
- Most people infected with Zika virus have no symptoms, or their symptoms which might include a rash, joint pain and red eyes - are mild.
- There is a strong association between Zika virus and Guillain-Barré syndrome (GBS), which is an autoimmune condition in which a person's nerves are attacked by their body's own immune system.
- Diagnosis of Zika virus is based on a person's recent travel history, their symptoms and pathology results. A blood or urine test can confirm a Zika infection.
- Zika virus was first identified in monkeys in Uganda in 1947.

Professor Dwyer spoke about Zika virus at the RCPA's Pathology Update Conference in Sydney in February, and at the Australasian Society for Infectious Diseases Annual Conference in April.

Zika virus was covered in the February 2016 edition of ePathWay.

You are welcome to circulate this article to your contacts, share it on your social media platforms and forward it to any relevant contributors and experts for them to share and post on their websites. If you do reproduce this article in any such fashion you must include the following credit:

This article appeared in the April 2017 Edition of ePathWay which is an online magazine produced by the Royal College of Pathologists of Australasia (http://www.rcpa.edu.au/ Library/Publications/ePathway).

« Back to Home Page

Copyright © 2017 The Royal College of Pathologists of Australasia

RCPA - Durham Hall - 207 Albion St Surry Hills NSW 2010 AUSTRALIA | (+61) 2 8356 5858 | www.rcpa.edu.au

Privacy Policy | Legal | Disclaimer



Issue #068

Is pathology ready for a digital makeover?



Dr Eric Glassy, Anatomical Pathologist and President of the Digital Pathology Association in the USA, invited pathologists at February's Pathology Update to stick out their thumb drives and hitch a ride through the world of digital pathology. He challenged them to envisage the leap from analogue to digital, and along the way zoomed in on six key uses in pathology.

In summary, Dr Glassy said digital pathology could be used for:

- 1. Multidisciplinary Case Conferences (MDCCs) where pathologists present whole slide image [1] presentations rather than still photographs of regions of interest to clinicians and surgeons.
- 2. Image analysis including finding rare events that might be missed with analogue technology; quantifying what is seen under the microscope such as the number of cell divisions (mitoses); and simultaneously testing two or more substances on the same tissue sample (multiplexing).
- 3. Digital consults including sharing cases electronically with colleagues located anywhere in the world to perhaps get a second opinion on difficult cases; remote frozen sections where video images of a frozen section are transmitted and displayed on monitors and diagnosed remotely by pathologists; and checking in real time if cytology specimens are adequate.
- 4. <u>Education</u> including teaching medical residents and students using augmented reality; proficiency skills testing using virtual peripheral blood smears and other sample types; using QR codes in peer-reviewed journals and books to link to whole slide image scans that can spring to life before their eyes to make a quantum leap in the power of illustrations for the reader; and quality assurance as digital imaging makes it easier to share complex cases and review diagnoses.
- 5. Sharing cases with patients through links on the pathology report.

These uses for digital pathology are persuasive, especially when you zoom out and look at this bigger picture. Digital

technology has the capacity to hasten diagnosis, even when the pathologist and patient aren't in the same town, state or country, and consequently enable treatment to start earlier.

[1] A whole slide image is created using a single, high magnification digital image of an entire microscopic slide to create a virtual slide that can potentially be numerically analysed using computer algorithms.

Dr Eric Glassy presented the David Rothfield Memorial Oration '*Hitchhiker's Guide to Digital Pathology*' the RCPA's Pathology Update Conference in Sydney in February.

You are welcome to circulate this article to your contacts, share it on your social media platforms and forward it to any relevant contributors and experts for them to share and post on their websites. If you do reproduce this article in any such fashion you must include the following credit:

This article appeared in the April 2017 Edition of ePathWay which is an online magazine produced by the Royal College of Pathologists of Australasia (http://www.rcpa.edu.au/ Library/Publications/ePathway).

« Back to Home Page

Copyright © 2017 The Royal College of Pathologists of Australasia

RCPA - Durham Hall - 207 Albion St Surry Hills NSW 2010 AUSTRALIA | (+61) 2 8356 5858 | www.rcpa.edu.au

Privacy Policy | Legal | Disclaimer

Unsubscribe



Issue #068

Future digital trends could make pathology the ultimate App for medicine



Keeping up with digital trends can be as challenging as keeping up with the Kardashians. Adding the ever-changing medical landscape into the mix amplifies the complexity. Dr Eric Glassy, Anatomical Pathologist and President of the Digital Pathology Association in the USA, monitors digital trends and their application to pathology. He presented three themes at Pathology Update in February.

The fall of paper

The writing has been on the wall for a while, and it's getting bigger and bolder as the digital juggernaut keeps changing how we collect, store, use, and share knowledge.

"There is a move from traditional print to electronic media. Documents, reports, books, communication and the like will all be in the cloud and instantly available and interactive," explained Dr Glassy.

He outlined how this trend will affect pathologists:

- There will be a demand for more patient-friendly pathology reports driven by patient expectations.
- These pathology reports (no longer constrained by the limitations of paper) will include images, curated URLs, GPS-like features, and augmented reality.
- They will be integrated with other disciplines, such as radiology, to create more meaningful and understandable
 explanations. They will not only report the diagnosis but will also interpret a multitude of findings (molecular, genetic,
 morphology, etc.).

"These types of pathology reports can become a practice-differentiator," he explained.

The rise of smarties

Dr Glassy wasn't talking about the latest generation of tech savvy youth, but rather the Internet of Things (IOT) or smart devices.

"This means integrating smart phones and tablets into medicine. Having laboratory applications on a chip and other smart devices will also be universal," he explained.

Dr Glassy outlined how this trend will affect pathologists:

- Smart microscopes will connect to the IOT and enable pathologists to be more productive and accurate.
- Digital pathology will become more integrated into completing cases in terms of diagnosis and treatment options.
- Computers and hand-held devices will make pathologists better diagnosticians as they reshape their workflow.
- Dramatic workflow changes will occur including computer assisted analysis and pre-screening of slides with areas of interest highlighted.

"An example of the rise of smarties is a 'smart cutting board'. Pathologists use cutting boards to cut up surgical specimens before they are examined. New technology, such as the smarts being developed for ex-vivo microscopy, could be incorporated into this basic board to make it much more useful and 'diagnostic'. For example, it could weigh the specimen, scan it in stages during the cut up procedure, and store this information in a USB stick attached to the board," Dr Glassy explained

The quest for selfies

Dr Glassy said each disease has its own unique fingerprint or 'selfie', and new digital tools will advance the precision of diagnoses so that treatment can be individualised. This puts pathologists in the hot seat as translators and interpreters for clinicians.

"Pathologists once represented the 'Google' of medicine and they must recapture this role in terms of being translators for genomic medicine, interpreting the evidence for clinicians, and outlining the next steps in patient treatments," explained Dr Glassy.

He outlined how the trend for disease 'selfies' will affect pathologists:

- New image analysis algorithms will be developed such as immunoscore (a possible new method of classifying cancers)
 and immune profiling.
- Neoplastic tissue is multidimensional (tumour, stroma, inflammation, and immune response) and so new digital tools could facilitate treatment guidance.
- Pathologists will be the natural translators of complex molecular and genetic results that produce complex data sets (big data).

Once explained, the fall of paper, the rise of smarties and the quest for selfies are not as daunting. And when you consider where digital trends are steering the practice of medicine, there is a natural pinnacle.

"Pathology reports will become the centre of the medical record in terms of becoming a unifying document that provides not just a diagnosis, but a treatment plan and a GPS to healthy outcomes. Pathology will become the ultimate App for medicine."

Dr Glassy spoke about 'Riffs on Future Path' at the RCPA's Pathology Update Conference in Sydney in February.

You are welcome to circulate this article to your contacts, share it on your social media platforms and forward it to any relevant contributors and experts for them to share and post on their websites. If you do reproduce this article in any such fashion you must include the following credit:

This article appeared in the April 2017 Edition of ePathWay which is an online magazine produced by the Royal College of Pathologists of Australasia (http://www.rcpa.edu.au/ Library/Publications/ePathway).

« Back to Home Page

Copyright © 2017 The Royal College of Pathologists of Australasia

RCPA - Durham Hall - 207 Albion St Surry Hills NSW 2010 AUSTRALIA | (+61) 2 8356 5858 | www.rcpa.edu.au

Privacy Policy | Legal | Disclaimer